

Outcome Analysis of Ventriculoperitoneal Shunt in Terms of Complications In Patients of Congenital Hydrocephalus

Tejas D. Chotai¹, Ankur B. Pachani^{2*}

¹Assistant Professor of Neurosurgery,

Department of Neurosurgery, Baroda Medical College, Baroda, Gujarat, India.

^{2*}Associate Professor of Neurosurgery,

Department of Neurosurgery, P.D.U. Medical College, Rajkot, Gujarat, India.

ABSTRACT

Introduction: Ventriculo-peritoneal shunt is routinely performed in neurosurgery especially in Pediatric Neurosurgery. This study is a retrospective study to analyze the complications occurring in patients of congenital hydrocephalous who got operated at our centre.

Materials and Methods: This study was done by analyzing 90 cases referred to Department of Neuro Surgery, SSG Civil Hospital, Baroda Medical College, Baroda, Gujarat, India from November 2017 to April 2019. A minimum follow-up of 6 months was done. Hydrocephalus associated with Space occupying lesions, Intracranial hemorrhages, Neural tube defects were excluded.

Results: Total number of cases operated during this period was 90. 59(65.6%) were male, 31 (34.4%) were female. Complications were observed in 30/90 (33.3%) cases. Out of 30 cases shunt block 16 cases (53.4%) was a major cause of complication followed by Infection i.e. 6 cases (20%). There was no mortality observed in our cases.

Conclusion: This procedure has a high complication rate but now due to again popular endoscopic third ventriculostomy

INTRODUCTION

Disease of central nervous system can be very challenging and distressing, particularly in children. Hydrocephalous (congenital) is a commonly encountered neurological condition in Pediatric Neurosurgery and has estimated incidence of 1-2 per 1000 live births.^{1,2} Ventriculo- peritoneal shunt is a standard procedure done in these cases. This procedure has high complication rate.³ This is a retrospective study to analyze such complications of shunt surgeries, requiring shunt revisions, have been studied in literature.^{4,5} Shunt complications can be Mechanical (Block), Infection, Functional failure, Displacement etc. These complications may lead to intellectual impairment and sometimes death. It also causes emotional and financial burden.⁶

MATERIALS AND METHODS

This study was conducted from November 2017 to April 2019 in 90 patients referred to Department of Neuro Surgery, SSG Civil Hospital, Baroda Medical College, Baroda, Gujarat, India. All the which can be safely used in certain cases above a set age, has given us an option, but still in age group of 0-6 months ventriculo-peritoneal shunt is still a more popular and procedure of choice till any further alternative is available.

Keywords: Complications, Congenital Hydrocephalus, Outcome Analysis, Ventriculoperitoneal Shunt.

*Correspondence to:		
Dr. Ankur B. Pachani , Associate Professor of Neurosi Department of Neurosurgery, P.D.U. Medical College, Rajkot		
Article History:		
Received: 30-05-2019, Revised: 23-06-2019, Accepted: 21-07-2019		
Access this article online		
Website: www.ijmrp.com	Quick Response code	
DOI:		

10.21276/ijmrp.2019.5.4.070

patients presented to us with symptoms and signs like Decrease intake of feeds, Vomiting, Increase in size of head, Altered Sensorium etc. Patients with Space occupying lesions, Intracranial hemorrhages, Neural tube defects were excluded. A minimum follow-up of 6 months was kept with each patient. All the patients underwent MRI Brain to rule out associated pathology. All routine blood investigations were done and standard protocol for operative fitness was followed. In each patient CHHABRA'S shunt, Medium pressure with a "Slit and Spring" valve was used. The ventricular end was placed through burr hole at Keen's point into ipsilateral lateral ventricle. The shunt tube was passed subcutaneously and placed in supra hepatic space through skin incision in Right upper guadrant. Blood loss was approximately 5-10 ml per case. Intravenous antibiotics were given for 3 days post operatively. Patient was discharged if there were no immediate complications and followed up in outdoor basis. The follow-up was taken on the basis of Relieve of symptoms, Decrease in head

size, Milestones, Seizures etc. Functionality of a VP shunt was checked by compressibility and rapid filling of shunt chamber. If there was non-improvement then only, repeat imaging was performed.

RESULTS

A total number of 90 cases were operated, Out of which 59 (65.6%) were male, 31 (34.4%) were female.

Out of 90 cases, 60 (66.7%) presented with aqueductal stenosis and 30 (33.3%) presented with Infections like Pyogenic Meningitis or Tubercular Meningitis.

30/90 cases had complications which is 33.3% Out of 30 cases, 18 (60%) were male and 12 (40%) were female.

Out of 30 complications;

- 1. Shunt Blockage: 16/30 cases (53.4%)
- 2. Infection: 6/30 cases (20%)
- 3. Chamber Migration:2/30 cases (6.7%)
- 4. Malfunction: 2/30 cases (6.7%)
- 5. Tip displacement: 1/30 cases (3.3%)
- 6. Exposed Shunt: 1/30 cases (3.3%)
- 7. Seizure: 1/30 cases (3.3%)
- 8. CSF Varix: 1/30 cases (3.3%)

Table 1: Age wise distribution in Cases of Aqueductal Steposis

Aqueuuciai Sienosis			
Aqueductal	Age		
Stenosis	0-6	>12	
(60 cases)	months	moths	months
Male	26	6	5
	(43.4%)	(10%)	(8.3%)
Female	14	4	5
	(23.3%)	(6.7%)	(8.3%)

Table 2: Age wise	distribution	in Cases	of Infections
I able Z. Aye wise	uistiibution	111 00363	

Infections	Age		
(30 cases)	0-6	7-12	>12
	months	moths	months
Male	15	3	4
	(50%)	(10%)	(13.3%)
Female	5	2	1
	(16.7%)	(6.7%)	(3.3%)

Table 3: Age wise distribution in Total ca	ises: 90
--	----------

Age Distribution	Male	Female
0-6 months	41 (45.5%)	19 (21.1%)
7-12 moths	9 (10%)	6 (6.7%)
>12 months	9 (10%)	6 (6.7%)
Total	59	31

Table 4: Complications: Total 30 cases			
Age Distribution	Male	Female	
0-6 months	13 (43.4%)	7 (23.3%)	
7-12 moths	4 (13.3%)	3 (10%)	
>12 months	1 (3.3%)	2 (6.7%)	
Total	18	12	

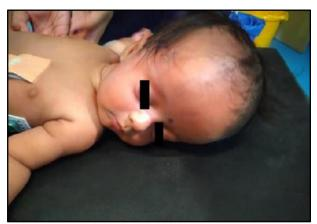

Fig 1: Pre-op Clinical Picture

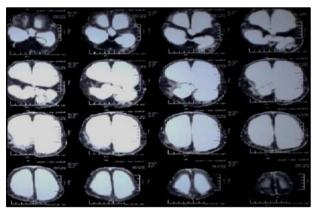

Fig 2: Pre-op MRI Brain T2w Image

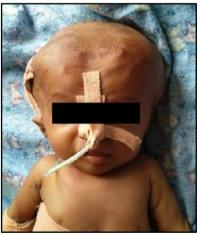

Fig 3: Post-op Clinical Picture

DISCUSSION

Ventriculo-peritoneal shunt still remains the mainstay of treatment for pediatric hydrocephalus cases especially in age group 0-6 months. It has sometimes very high complication rate, ranging from immediate post-operative to years of follow-up.⁷ Nulsen and Spitz, in 1949 demonstrated the first feasible, implantable shunt.⁸ Out of our 90 patients operated, 30 had immediate and late complications i.e. 33.3%. A nationwide survey in Japan revealed a 54.2% complication rate following CSF shunt in patients with congenital hydrocephalus.⁹ In our study it is 33.3% but our data is much smaller as compared to it, our study is comparable to study done in USA which prospectively analyzed 1036 cases where shunt failure was 33.2%.¹⁰ In our study the most common cause of congenital hydrocephalus was aqueductal stenosis 66.7%, the most common complication was Shunt blockage 53.4%, Shunt infection was 20%. Our Shunt blockage rate is quite high but infection rate is comparable to other studies.¹¹⁻¹⁵ In our study majority of the patients, presented within 1 year post surgery, which is comparable to Di Rocco et al¹⁶ and Piatt and Carlson.¹⁷ Our shunt migration was 6.7% which is an important cause of shunt failure. Our rate was less than Ahmed et al.¹⁸ This attributed to differential growth of thorax and neck in relation to head in infants. There was no mortality in our study because we think sample size is small and follow up period is limited hence as the follow up period increases, the rate of mortality and complications will go high as seen in different study.^{19, 20}

CONCLUSION

Ventriculo-peritoneal shunt still remains the procedure of choice for the pediatric age group hydrocephalus, although endoscopic third ventriculostomy has started to challenge the result in higher age group. V-P shunt has sometimes high rate of complications. Aqueductal stenosis remains the highest cause of congenital hydrocephalus. Shunt blockage followed by Infection remains the main cause of complication.

REFERENCES

 Kahle KT, Kulkarni AV, Limbrick DD Jr, Warf BC, Hydrocephalus in children, Lancet, 2016 Feb;387(10020):788-99.
Tully HM, Dobyns WB, Infantile hydrocephalus: a review of epidemiology, classification and causes, Eur J MedGenet/ 2014 Aug;57(8):359-68.

3. Gathura E, Poenaru D, Bransford R, Albright AL. Outcomes of ventriculoperitoneal shunt insertion in Sub- Saharan Africa. J Neurosurg Pediatr.2010 Oct;6(4):329-35

4. Sainte-Rose C, Piatt JH et al. Mechanical complications in shunts. Pediatr Neurosurg 1991 92;17:2-9.

5. Kaufman BA. Management of complications of shunting. Paediatr Neurosurg 2001;44:529-47.

6. McGirt MJ, Wellons III JC et al. Comparison of total versus partial revision of initial ventriculoperitoneal shunt failures. Pediatr Neurosurg 2003; 38:34-40.

7. Vinchon M, Rekate H, Kulkarni AV. Pediatric hydrocephalus outcomes: A review. Fluids Barriers CNS 2012;9:18.

8. Nulsen FE, Spitz EB. Treatment of hydrocephalus by direct shut from ventricle to jugular vain. Surg Forum. 1951:399-403.

9. Moritake K, Nagai H, Miyazaki T, et al. Analysis of a nationwide survey on treatment and outcome of congenital hydrocephalus in Japan. Neural Med Chir (Tokyo). 2007 Oct;47(10):453-60.

10. Riva-Cambrian J, Kestle JR et al.; Hydrocephalus Clinical Research Network. Risk factors for shunt malfunction in pediatric hydrocephalus: a multicenter prospective cohort study. J Neurosurg Pediatr. 2016 Apr;17(4):382-90

11. Kaufman BA, Mc Lone DG. Infection of cerebrospinal fluid shunts. In infection of the central nervous system. Scheld WM, Whitley RJ, Durack DT (Editors). Raven Press: New York; 1991. p. 561-85.

12. Morrice JJ, Young DG. Bacterial colonization of holter valves; a ten-year survey. Dev Med Child Neurol 1974;16:85-90.

13. Olsen L, Fryberg T. Complications in the treatment of hydrocephalus in children. Acta Pediatr Scand 1983;72:385-90.

14. Schoenbaum SC, Gardener P, Shillito J. Infections of the cerebrospinal fluid shunts: epidemiology, clinical manifestation and therapy. J Infect Dis 1975;131:543-52.

15. Sells CJ, Shurtleff DB, Loeser JD. Gram negative cerebrospinal fluid shunt-associated infections. Pediatr 1977;59:614-8.

16. Di Rocco C, Massimi L, Tamburrini G. Shunts vs. endoscopic third ventriculostomy in infants: Are there different types and/ or rates of complications? A review. Childs Nerv Syst 2006; 22: 1573-89.

17. Piatt JH Jr., Carlson CV. A search for determinants of cerebrospinal fluid shunt survival: Retrospective analysis of a 14-year institutional experience. Pediatr Neurosurg 1993;19:233-41.

18. Ahmed A, Sandlas G , Kothari P, Sarda D, Gupta A, Karkera P, et al. Outcome analysis of shunt surgery in hydrocephalus. J Indian Assoc Pediatr Surg. 2009 Jul;14(3):98-101

19. Tuli S, Tuli J, Drake J, Spears J. Predictors of death in pediatric patients requiring cerebrospinal fluid shunts. J Neurosurg 2004;100:442-6.

20. Lumenta CB, Skotarczak U. Long-term follow-up in 233 patients with congenital hydrocephalus. Childs Nerv Syst 1995;11:173-5.

Source of Support: Nil.

Conflict of Interest: None Declared.

Copyright: © the author(s) and publisher. IJMRP is an official publication of Ibn Sina Academy of Medieval Medicine & Sciences, registered in 2001 under Indian Trusts Act, 1882.

This is an open access article distributed under the terms of the Creative Commons Attribution Non-commercial License, which permits unrestricted non-commercial use, distribution, and reproduction in any medium, provided the original work is properly cited.

Cite this article as: Tejas D. Chotai, Ankur B. Pachani. Outcome Analysis of Ventriculoperitoneal Shunt in Terms of Complications In Patients of Congenital Hydrocephalus. Int J Med Res Prof. 2019 July; 5(4):285-87. DOI:10.21276/ijmrp.2019.5.4.070